ANNEX

The egg was found ruptured and the hatchling was premature with the yolk sac still visible externally.



(Photo credit: NParks)

The sea turtle hatchling weighed just 10g when it hatched.



(Photo credit: Wildlife Reserves Singapore)

Thorough veterinary checks were conducted by WRS veterinarians, Dr Yaoprapa Mathura (left) and Dr Abraham Mathew (right) on 3 January this year, which included a full blood profile, x-rays and morphometrics.

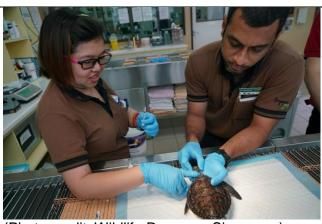

(Photo credit: Wildlife Reserves Singapore)

Veterinary checks indicated that the sea turtle was a healthy specimen and in superb body condition.



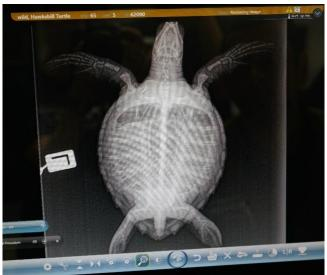

(Photo credit: Wildlife Reserves Singapore)

Dr Yoaprapa Mathura, veterinarian (left) and Mulyadi Junid, vet keeper (right), check the sea turtle's microchip, which will allow for identification should it return to our shores.



(Photo credit: Wildlife Reserves Singapore)

After the turtle was released, it scurried into the sea and started swimming immediately.



(Photo credit: NParks)

It swam around the shallow lagoon waters and Sargassum seaweed, and rested on the shallow reef slope before breaking surface and swimming out to sea.







(Photo credit: NParks)